


**PATIENT PRESENTING CLINICAL SIGNS**

**PATIENT** Henry Cuthill-Luft  
**PRESENTING CLINICAL SIGNS** History: Urinating only once every 24 hours but then urinates normally with no stranguria or dysuria. Normal appearance of the urine.

**SPECIES** Physical Examination: N/A.

Feline Urinalysis: N/A.

**BREED** CBC: N/A.

Ragdoll Serum Biochemistry: N/A.

Radiographic Findings: N/A.

**SEX**

MN

**Age**

12 years

**ULTRASONOGRAPHIC EXAMINATION OF THE ABDOMEN**
**Urinary System**

Full urinary bladder with a normal thickness and appearance of the wall. Small amount of hyperechogenic sediment present. No uroliths evident.

**WEIGHT**

4.95 kg

Normal trigone area, proximal urethra, and iliac blood vessels.

Normal iliac lymph nodes. Ureters not visualized.

**INTERPRETED BY**

Remo Lobetti, BVSc,  
 MMedVet (Med), PhD, Dipl.  
 ECVIM

Normal renal size (left 4.3 cm, right 4.6 cm) and echogenic appearance, some loss of cortico-medullary differentiation, and normal pelvis and capsule.

**Reproductive System**

N/A.

**IMAGING PERFORMED BY**

Dr Sarah Barthelemy

**Adrenal Glands**

Normal position, echogenic appearance, shape, and size.

**HOSPITAL NAME**

Sanctuary Veterinary  
 Hospital

**Spleen**

Normal size and echogenic appearance. Smooth homogenous parenchyma, regular curvilinear capsule, and normal vasculature. No evidence of inflammatory, neoplastic, infarction, or infiltrative changes noted.

**REFERRING VET**
**Liver**

Normal size, echogenic appearance, portal markings, and regular curvilinear capsule. No nodules or masses evident. Small gall bladder containing normal anechoic bile. Normal thickness and echogenic appearance of the gall bladder wall. Normal bile duct.

**INVOICE**

303772

**Gastrointestinal**
**DATE**

1/16/23

Normal appearance of the stomach, duodenum, small intestine, ileo-cecal junction, and colon with no loss of layering, normal wall thickness (jejunum 0.22 cm) and peristalsis, and no distension of the lumen.



**PATIENT** *Pancreas*

Henry Cuthill-Luft

Normal size with a hypoechogenic appearance. Regular capsule. Normal echogenic appearance of the mesentery and fat surrounding the pancreas.

**SPECIES** *Free Abdomen*

Feline

No mesenteric lymphadenomegaly.  
No ascites.

**BREED**

Ragdoll

**ULTRASONOGRAPHIC FINDINGS**

**SEX**

Primary Findings:

MN

- None.

**Age**

Secondary Findings:

12 years

- Urinary bladder sediment.
- Age-related renal and pancreatic changes.

**WEIGHT**

4.95 kg

**INTERPRETATION OF THE FINDINGS & FURTHER RECOMMENDATIONS**

In essence a normal ultrasound examination of the abdomen.

With the history, orthopedic and neurological disease would need to be considered.

Further assessment would be urinalysis and orthopedic and neurological examinations.

**INTERPRETED BY**

Remo Lobetti, BVSc,  
MMedVet (Med), PhD, Dipl.  
ECVIM

**IMAGING PERFORMED BY**

Dr Sarah Barthelemy

**HOSPITAL NAME**

Sanctuary Veterinary  
Hospital

**REFERRING VET**

**INVOICE**

303772

**DATE**

1/16/23



**PATIENT**

Henry Cuthill-Luft

**SPECIES**

Feline

**BREED**

Ragdoll

**SEX**

MN

**Age**

12 years

**WEIGHT**

4.95 kg

**INTERPRETED BY**

Remo Lobetti, BVSc,  
 MMedVet (Med), PhD, Dipl.  
 ECVIM

**IMAGING PERFORMED BY**

Dr Sarah Barthelemy

**HOSPITAL NAME**

Sanctuary Veterinary  
 Hospital

**REFERRING VET**

**IMAGES**

**Urinary bladder**



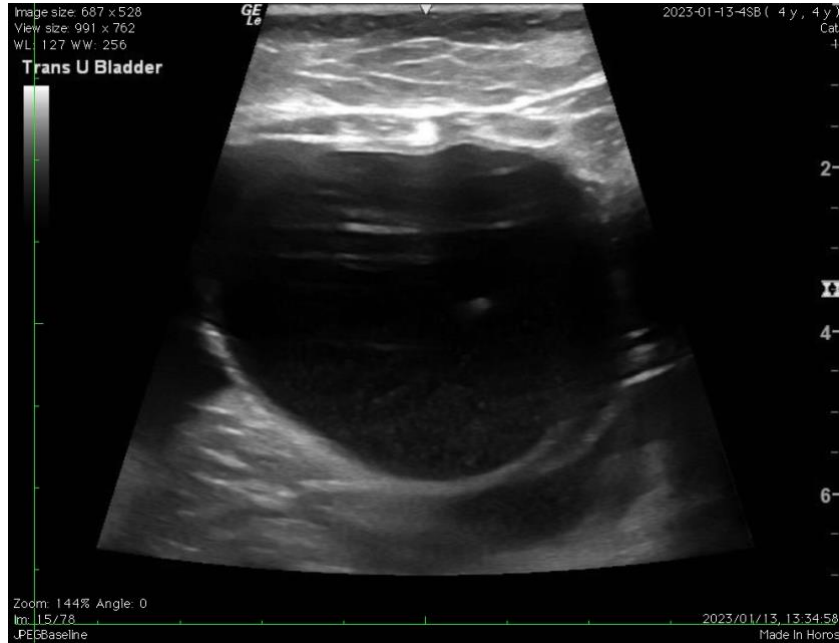

**The information and recommendations provided are based on the images presented by the referring veterinarian. No evaluation can be communicated regarding pathology that was not visible in the image/video clips provided.**

Thank you for this referral. If the clinical or image interpretation does not parallel your findings or if I can be of any further assistance, please contact me.

**Remo Lobetti, BVSc, MMedVet (Med), PhD, Dipl. ECVIM (Internal Medicine)**  
[rlobetti@mweb.co.za](mailto:rlobetti@mweb.co.za)

**INVOICE**

303772

**DATE**

1/16/23